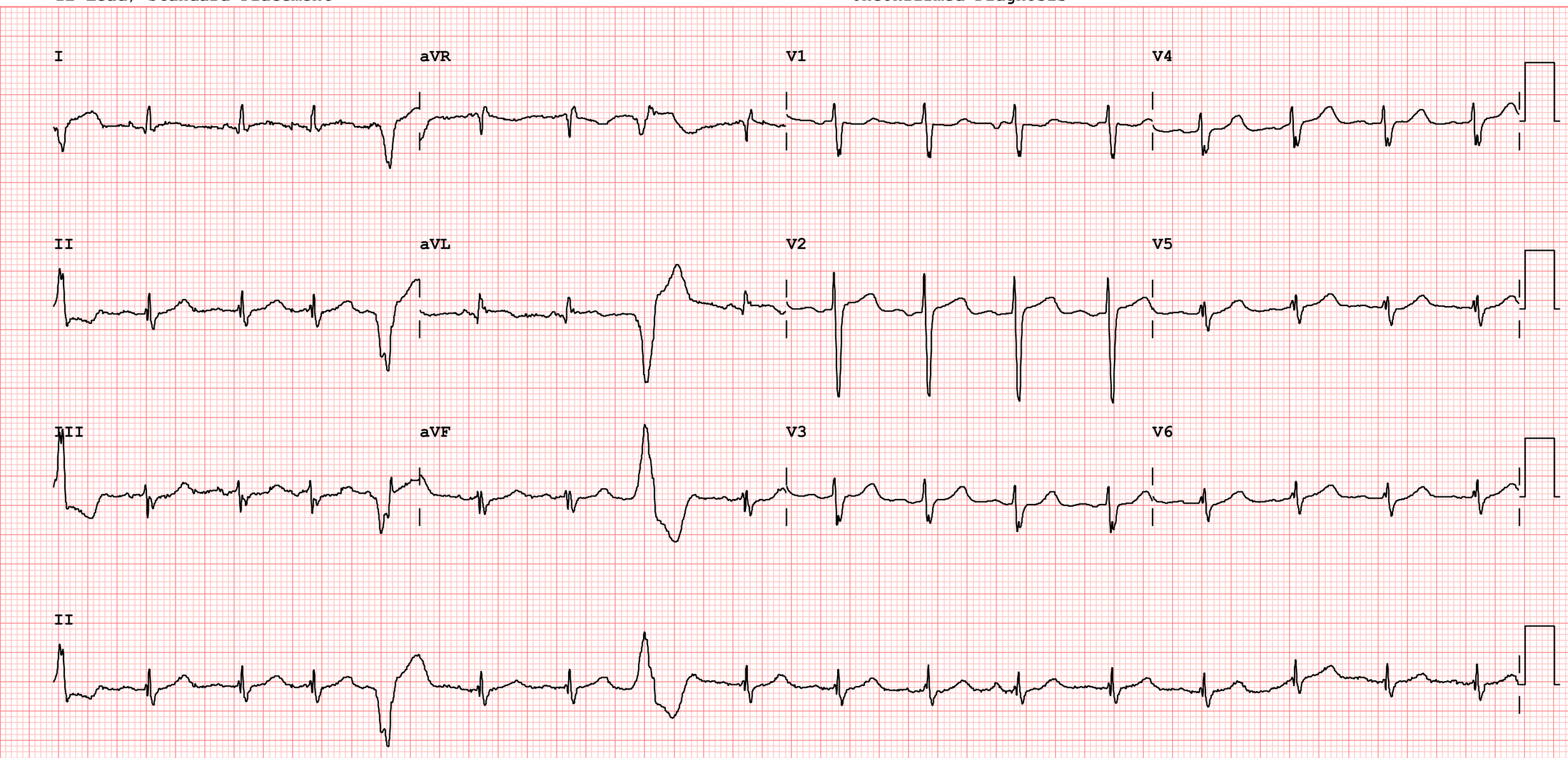
NOMULA ANURADHA 31/01/2024 18:19:20

41 Years Female SRINIVASA HEART CENTRE,HNK,WGL.

Rate	99	. SINUS TACHYCARDIA.....rate> 99
RR	606	. MULTIFORM VENTRICULAR PREMATURE COMPLEXES.....short R-R, variable morphology
PR	131	. LAD, CONSIDER LEFT ANTERIOR FASCICULAR BLOCK.....axis(240,-40), S>R II III aVF
QRSD	115	. BORDERLINE LOW VOLTAGE, EXTREMITY LEADS.....all extremity leads <0.6mV
QT	343	
QTcB	441	
QTcF	405	
--AXIS--		
P	-9	
QRS	-50	
T	59	

- ABNORMAL ECG -

12 Lead; Standard Placement Unconfirmed Diagnosis



Device: Speed: 25 mm/sec Limb: 10 mm/mV Chest: 10.0 mm/mV F 60~ 0.15-150 Hz 100B CL P?